RÔLE PHYSIOLOGIQUE DANS LA TRANSMISSION SONORE.



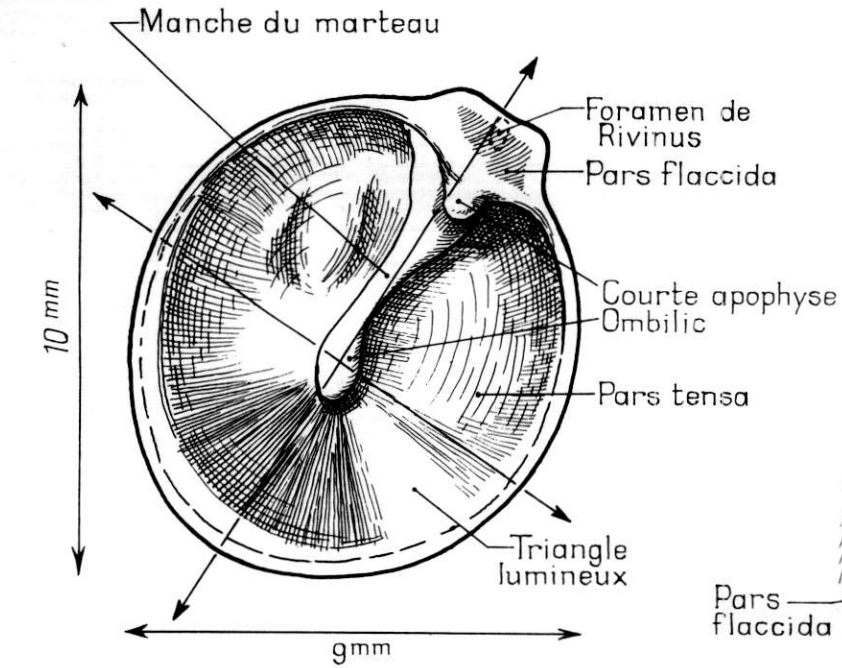

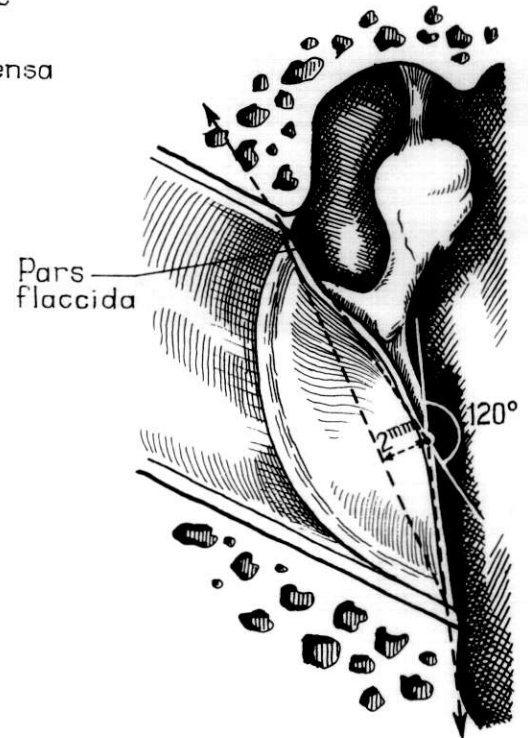

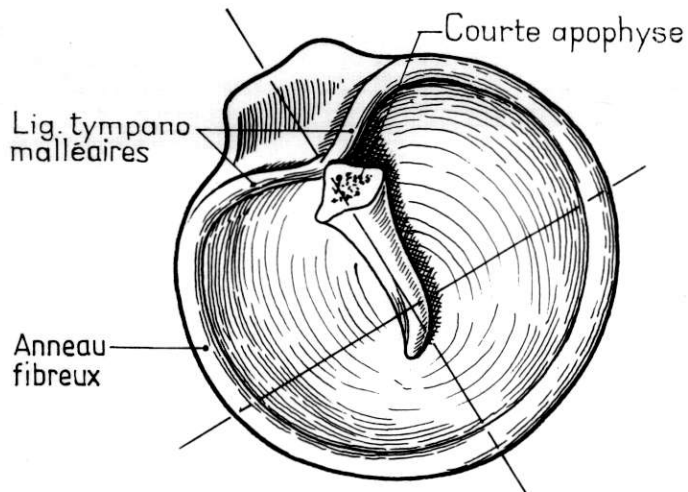

MEMBRANE TYMPANIQUE. — Forme. Dimensions. Orientation.



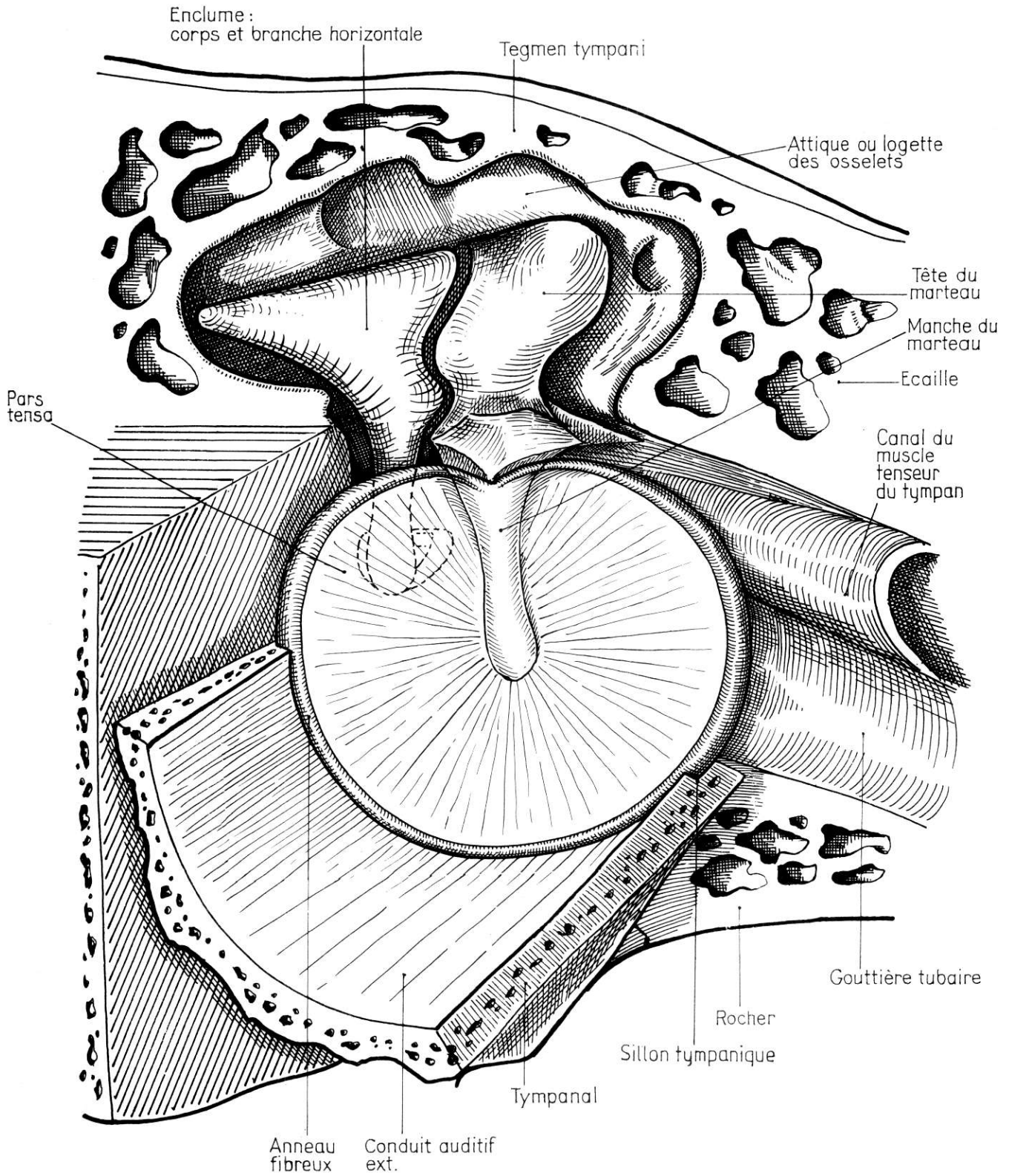

MEMBRANE TYMPANIQUE. — Insertion de la Pars Tensa.



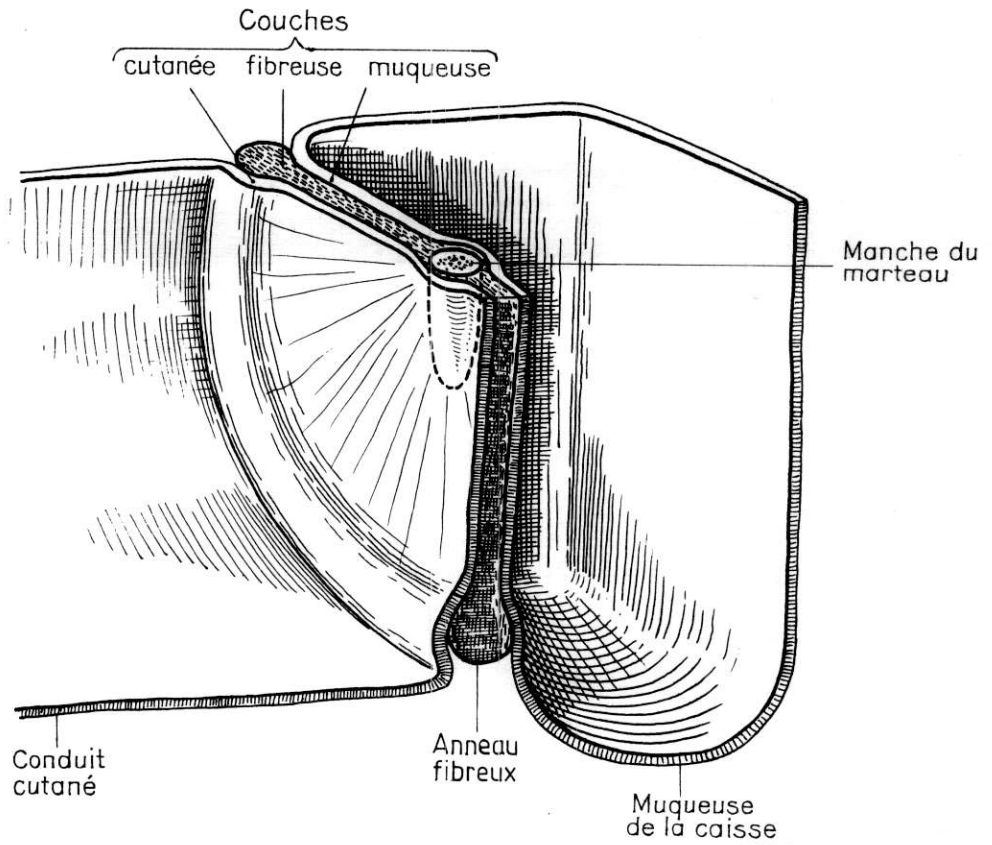

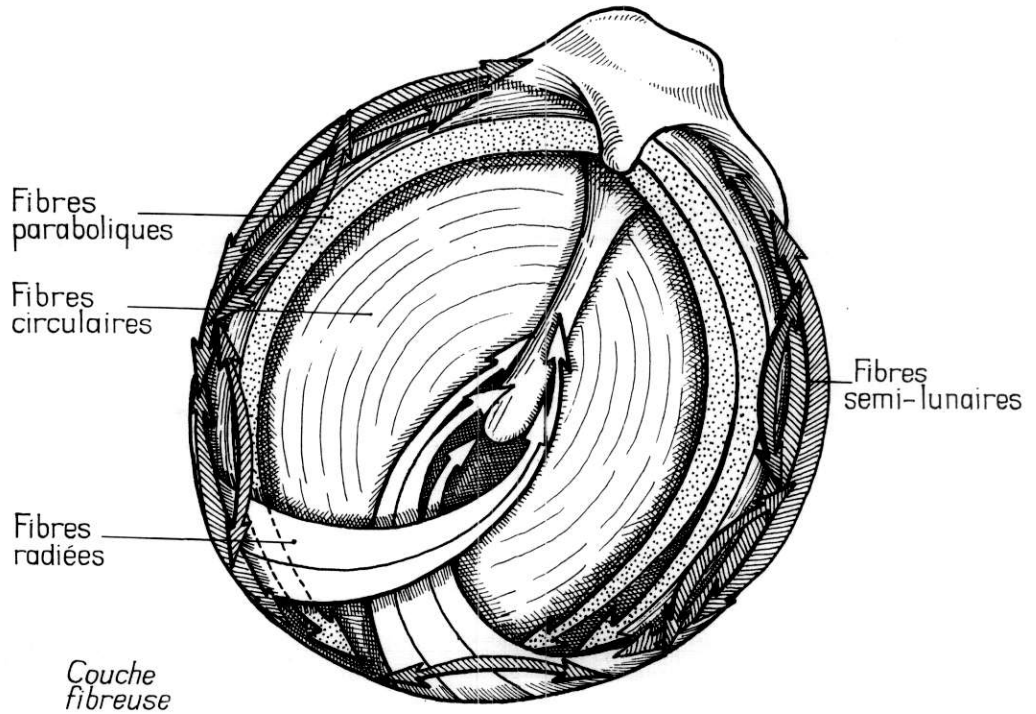

MEMBRANE TYMPANIQUE. — Structure.

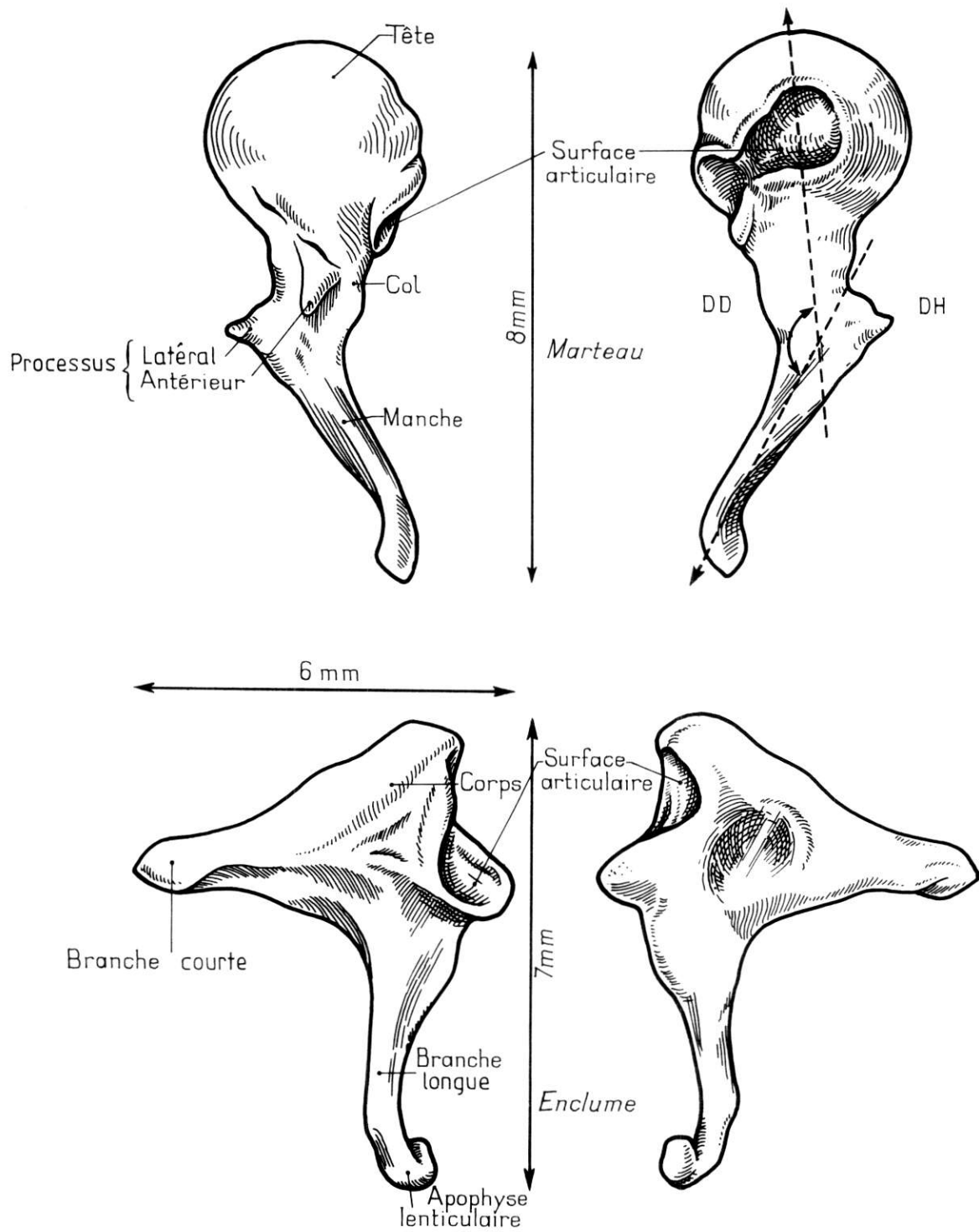

MARTEAU ET ENCLUME.

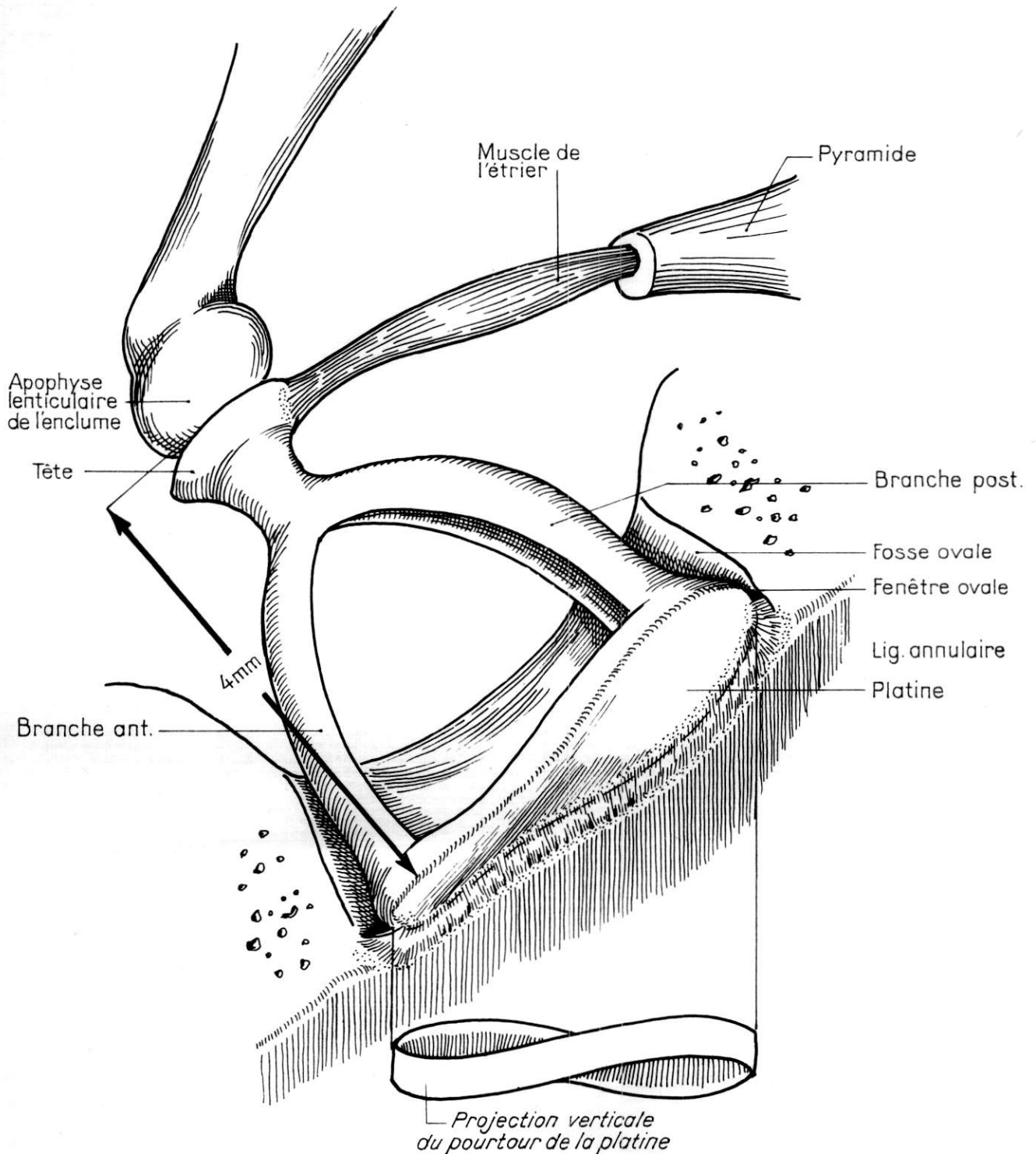

ÉTRIER ET LIGAMENT ANNULAIRE.

(Vue supéro-interne).

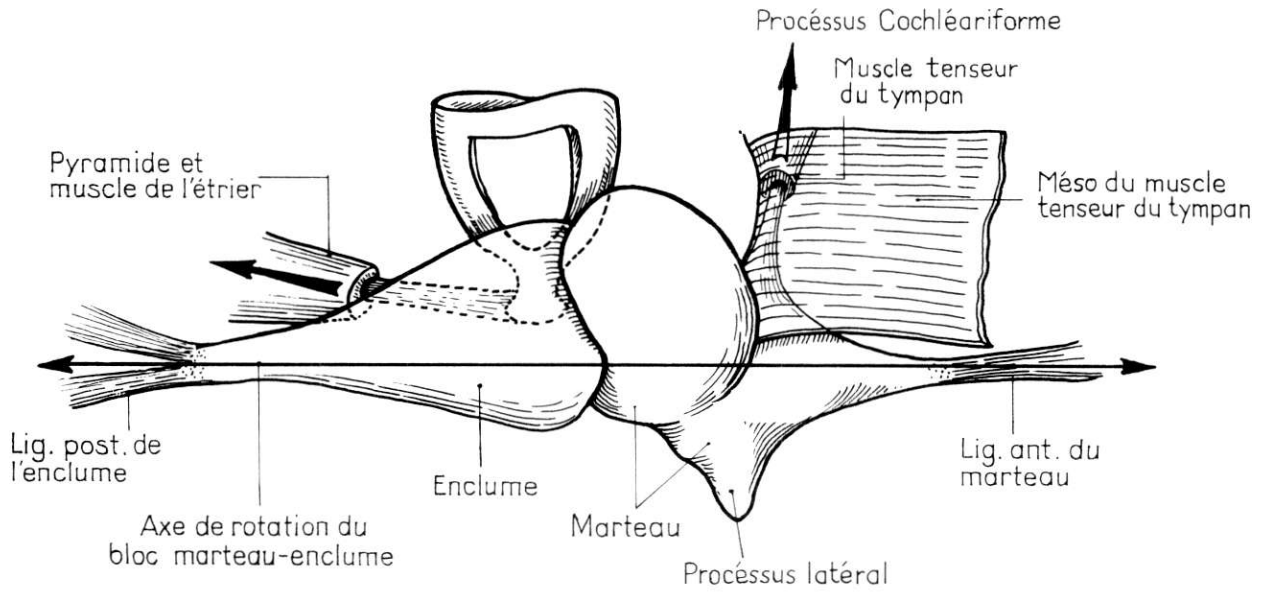

Vue supérieure



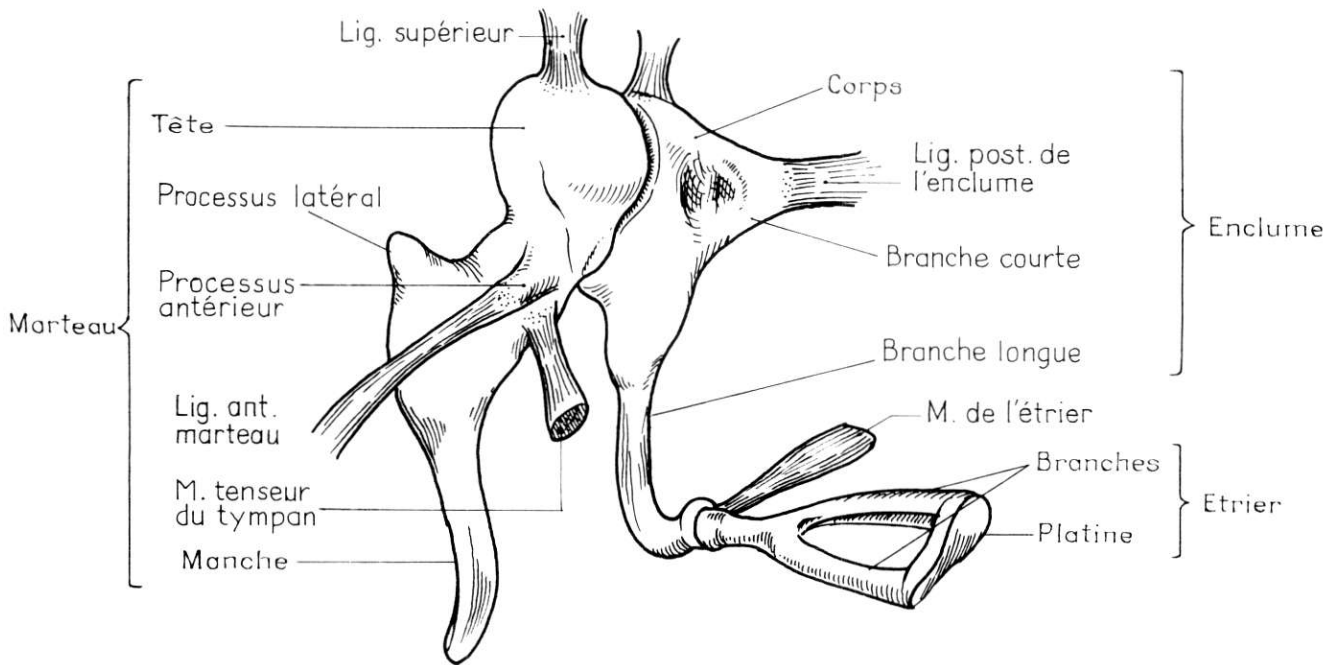

Vue antéro-intérieure

ARTICULATION DES OSSELETS ENTRE EUX, LIGAMENTS ET MUSCLES.



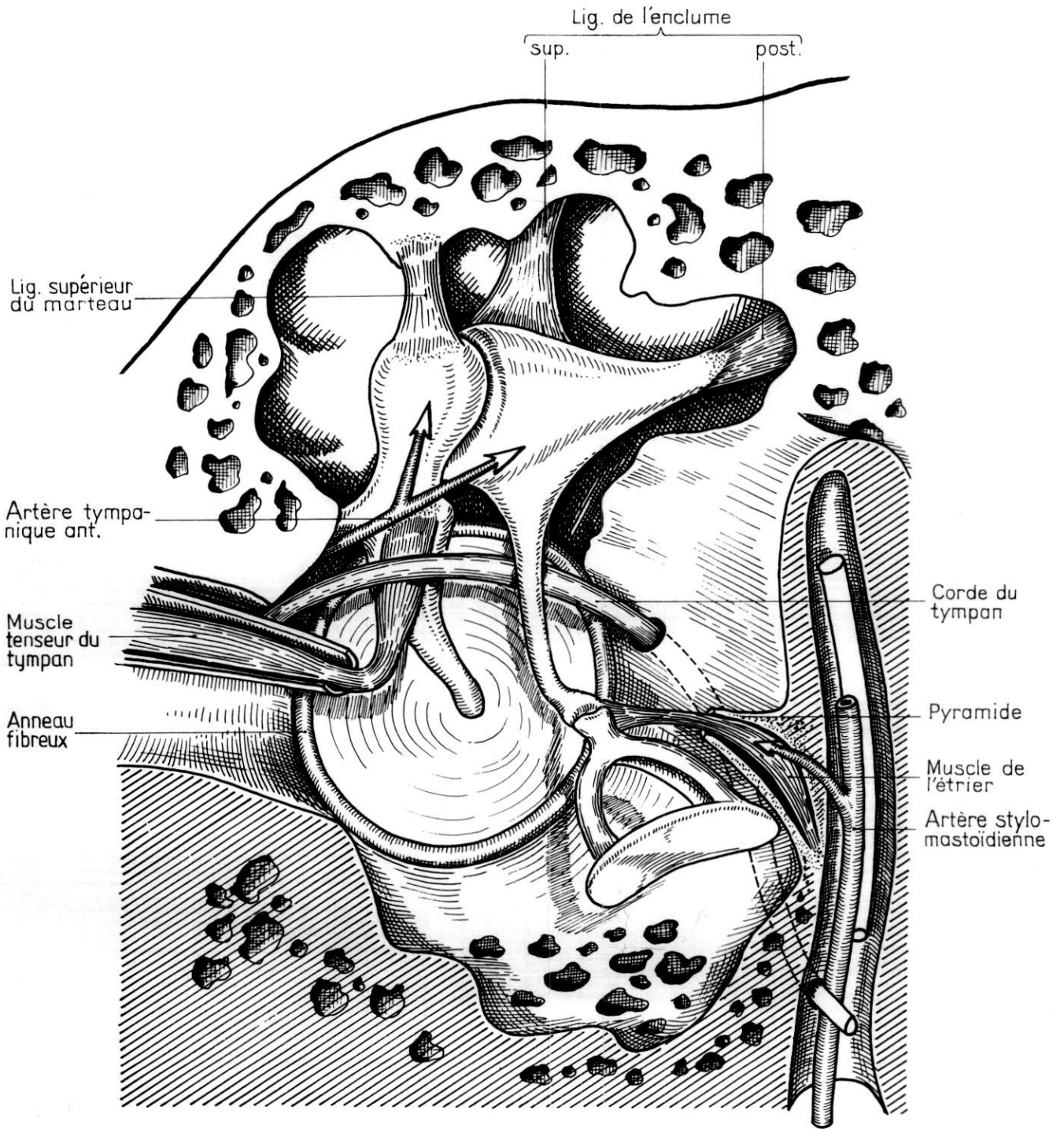

LIGAMENTS, MUSCLES ET ARTÈRES DES OSSELETS.