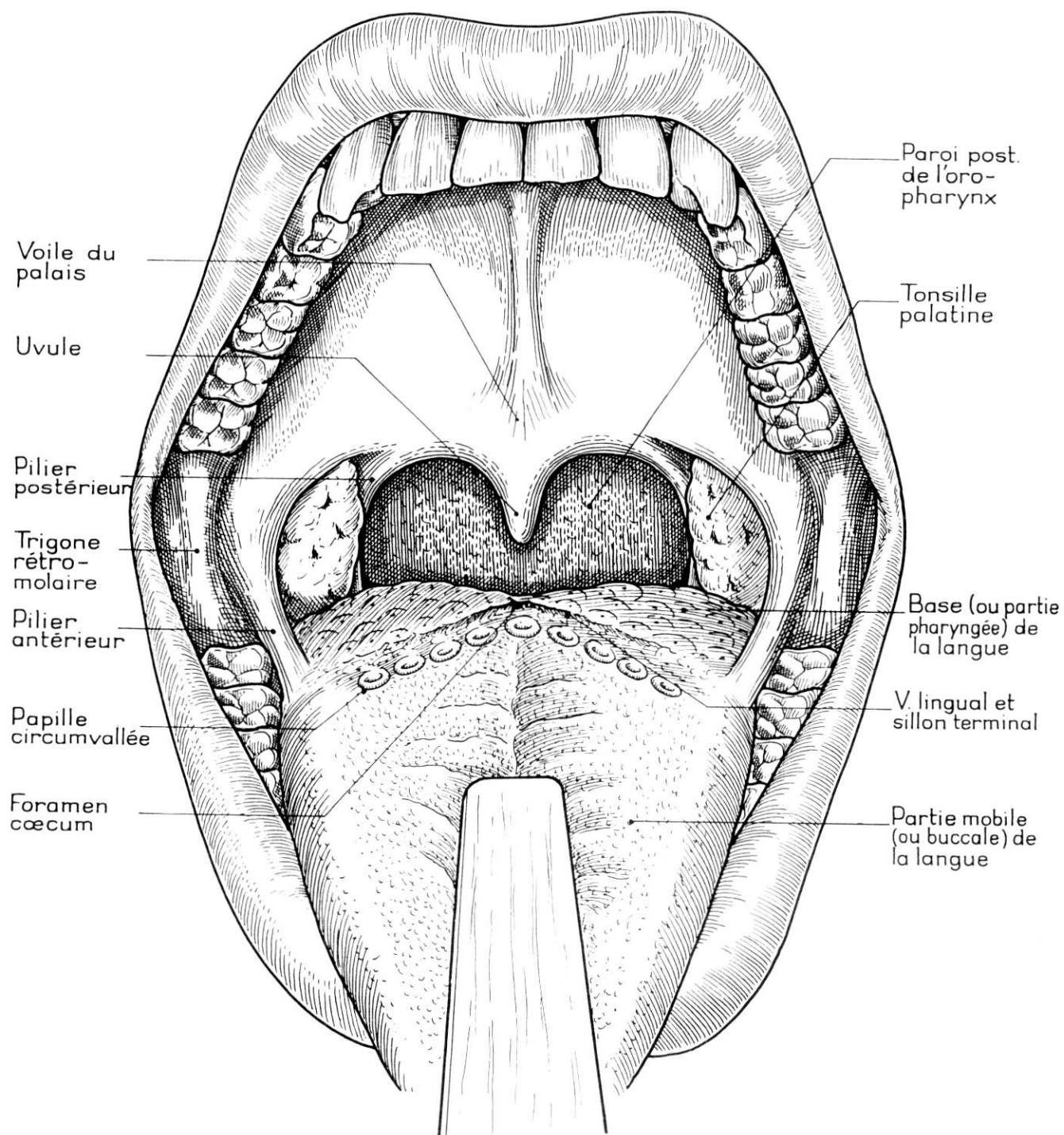
SITUATION.



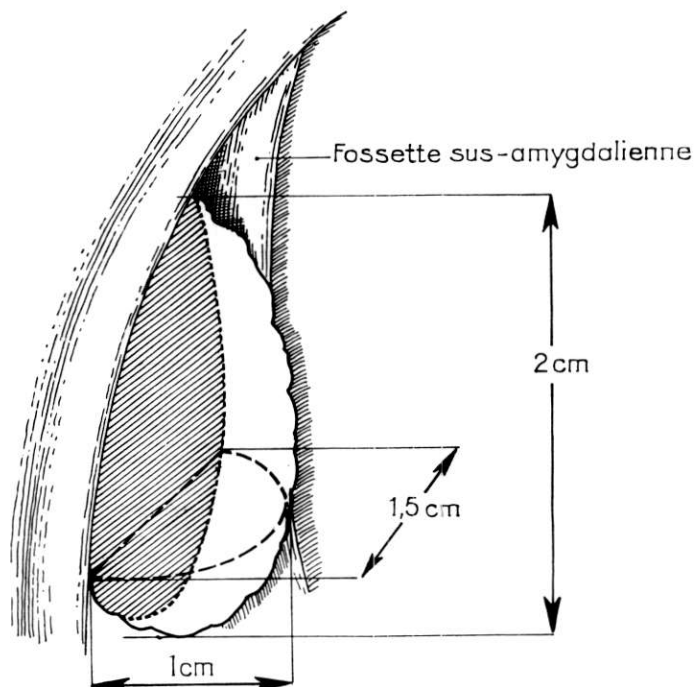

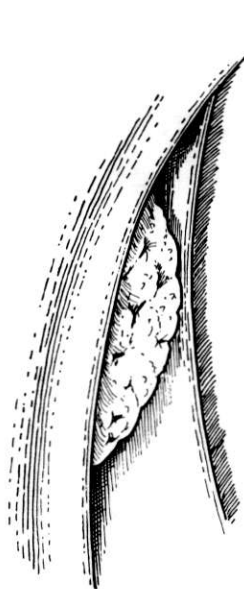

enchâtonné

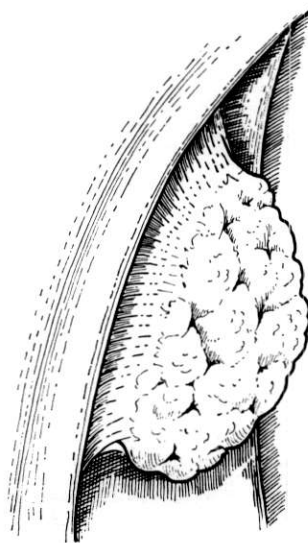

pédiculé

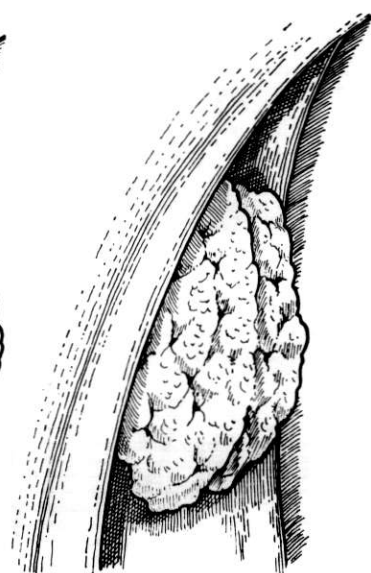

normal

Types**FORME ET DIMENSIONS.**



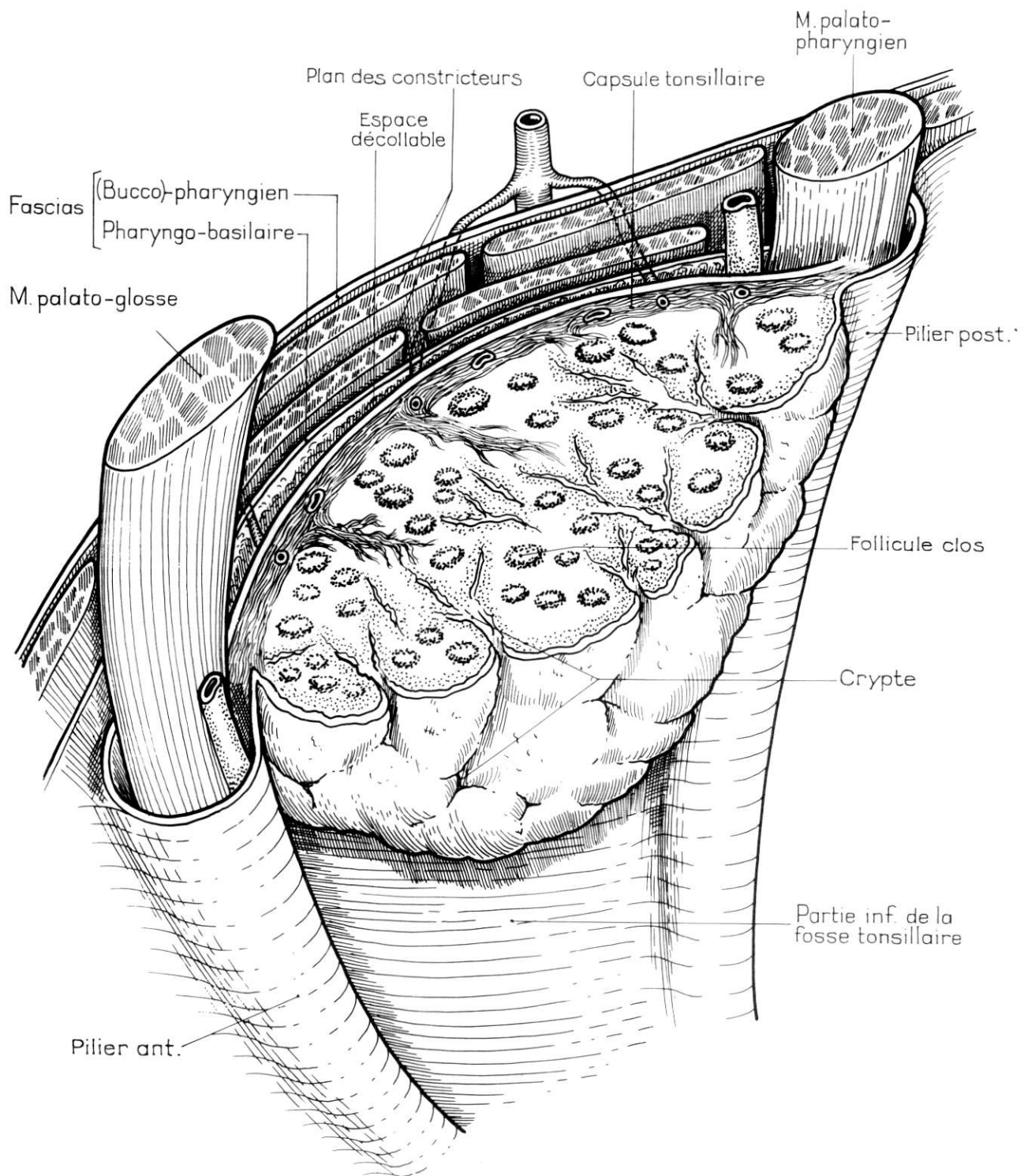

FOSSE TONSILLAIRE. — Constitution et rapports avec la capsule.



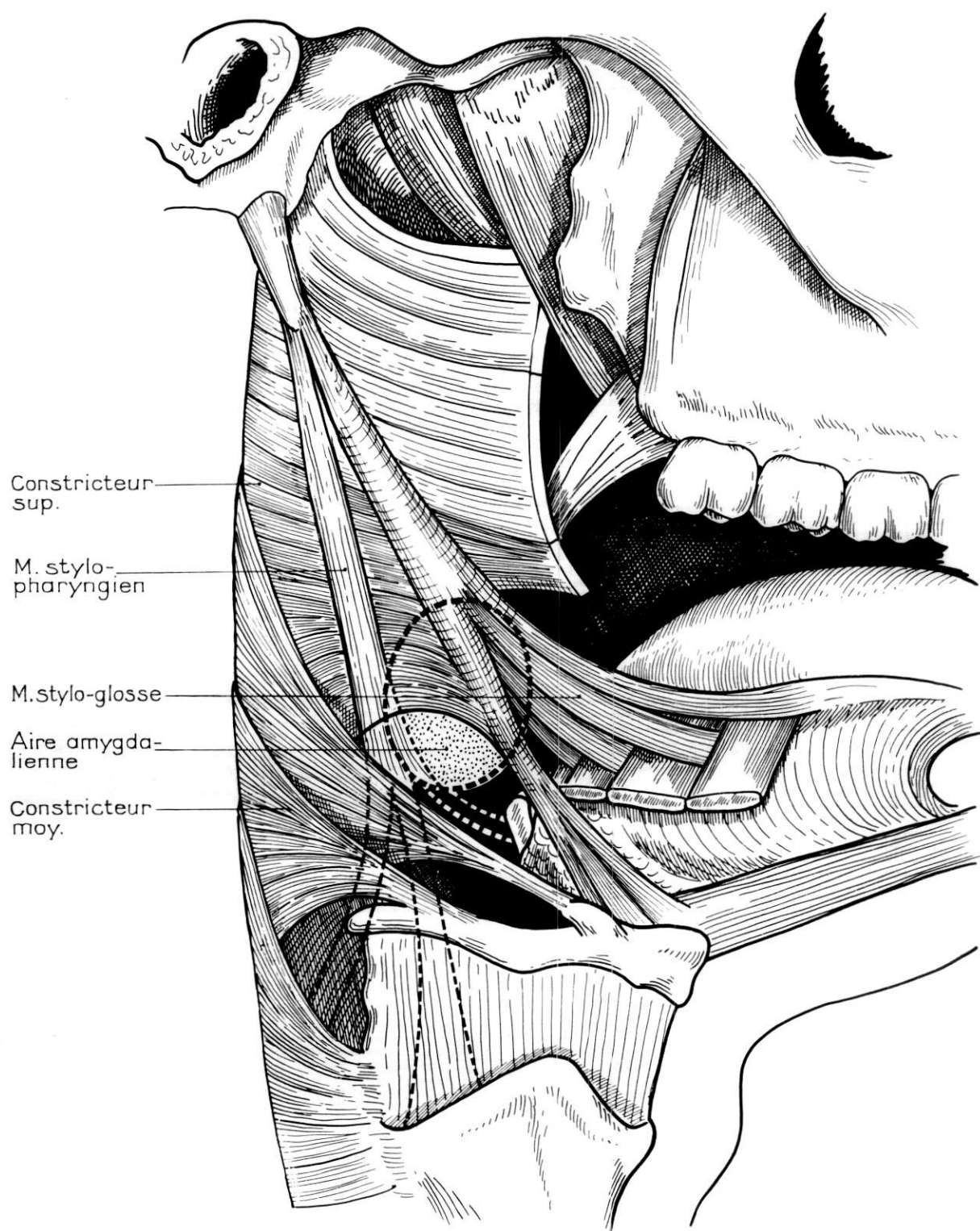

PAROI LATÉRALE DE LA LOGE. — Vue latérale.



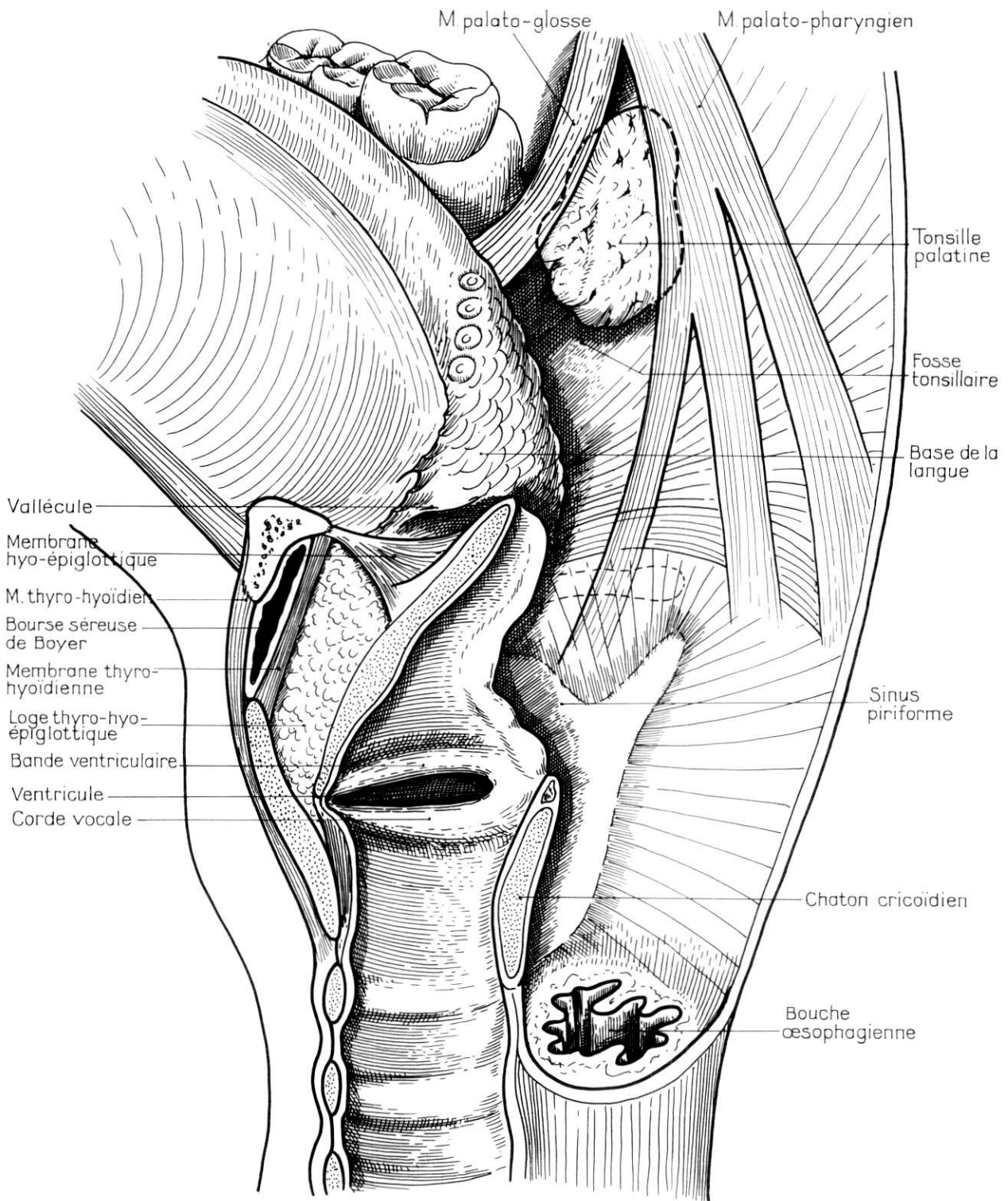

LES MUSCLES DES PILIERS DU VOILE. — Vue médiale.

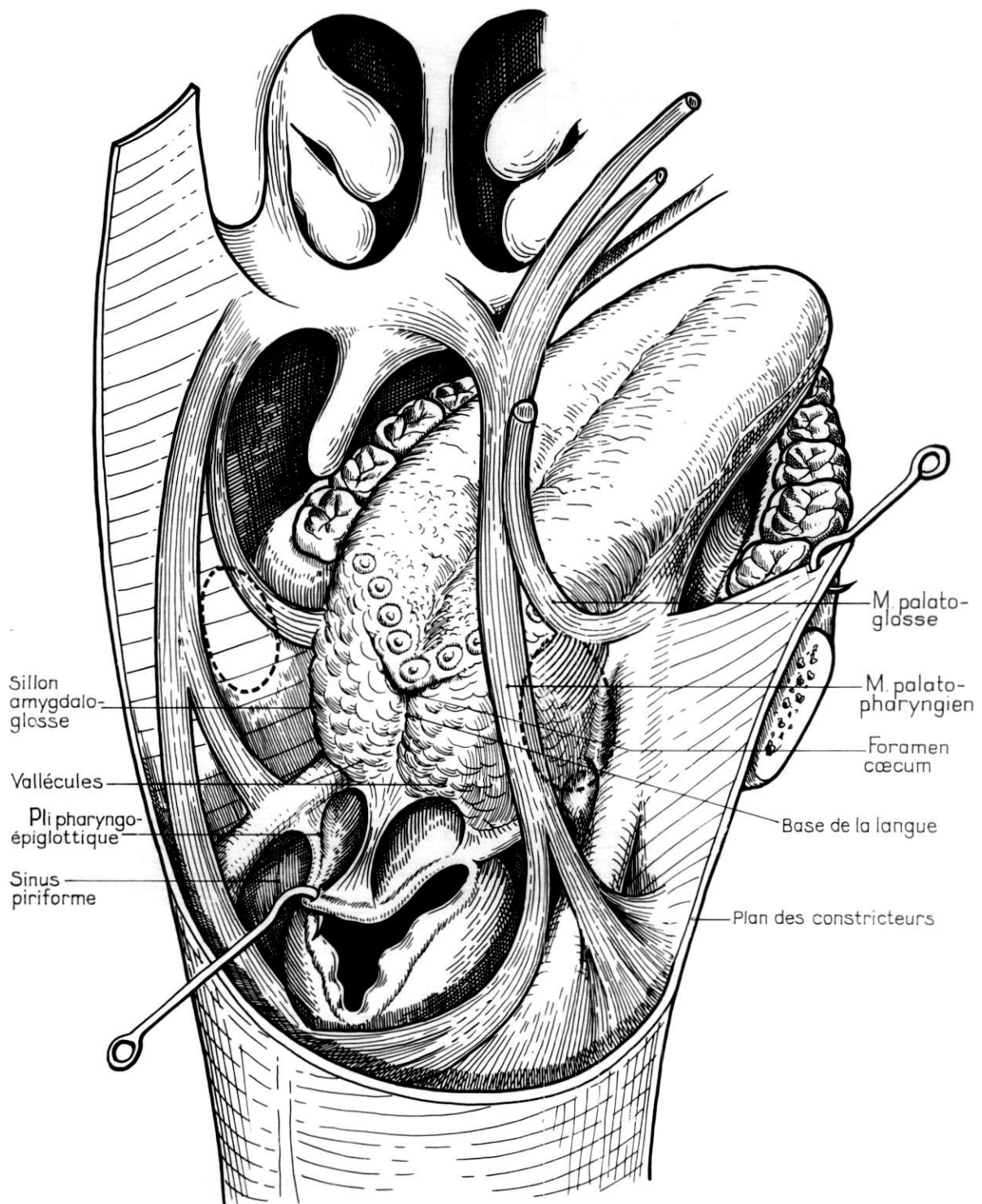

LES MUSCLES DES PILIERS DU VOILE. — Vue postéro-latérale.

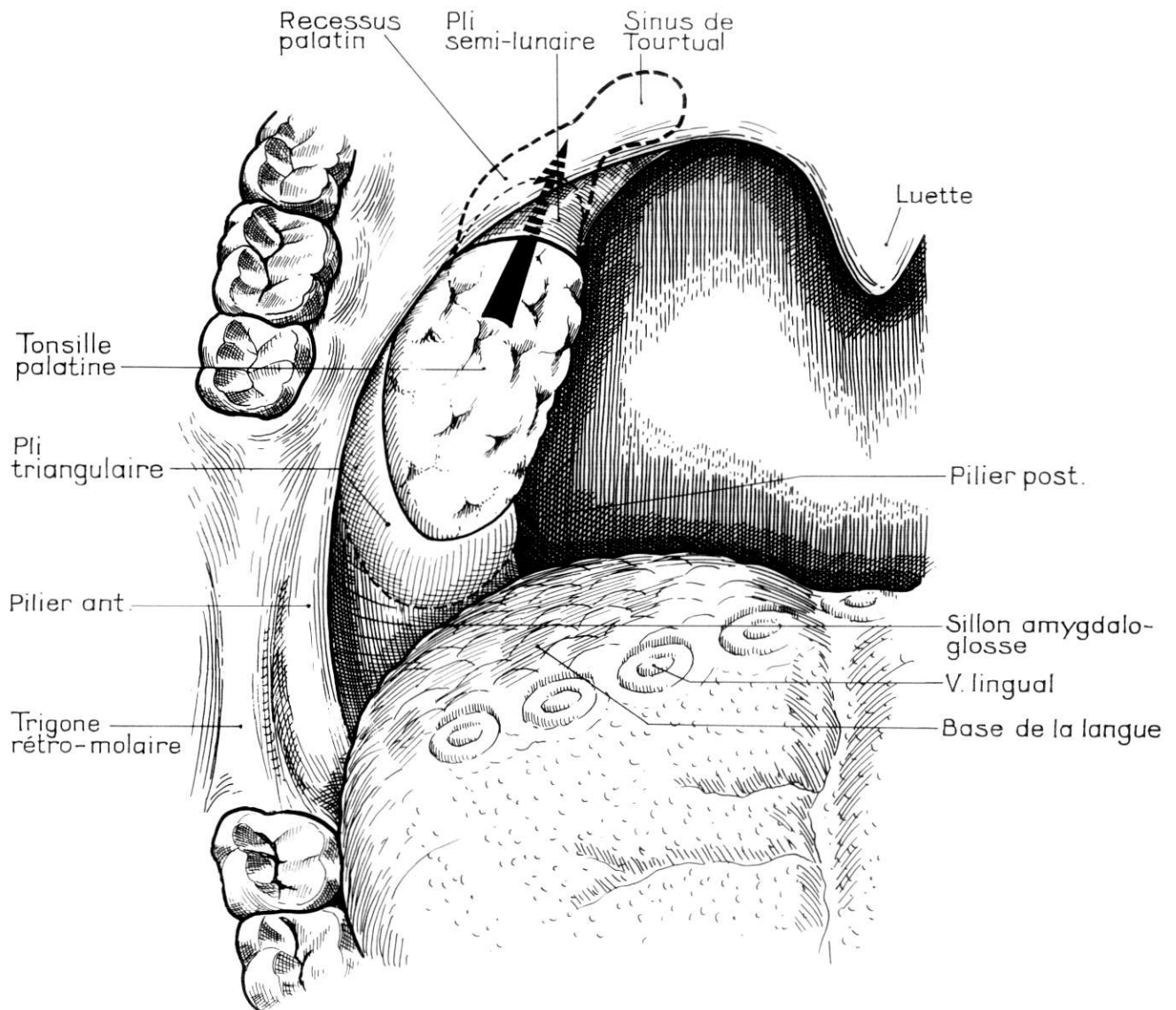

LOGE AMYGDALIENNE. — Vue antéro-médiale.

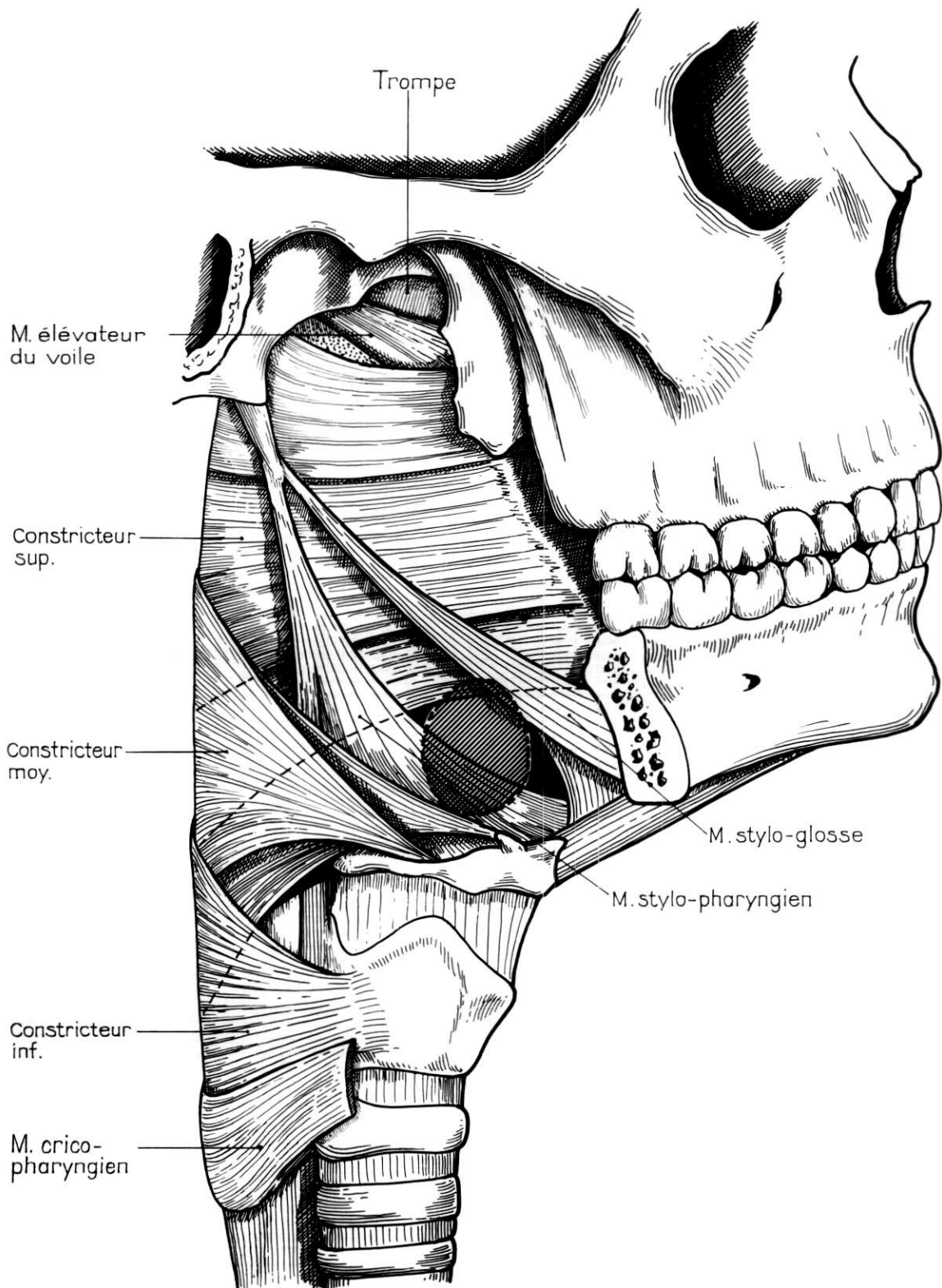

**AIRE DE PROJECTION.**



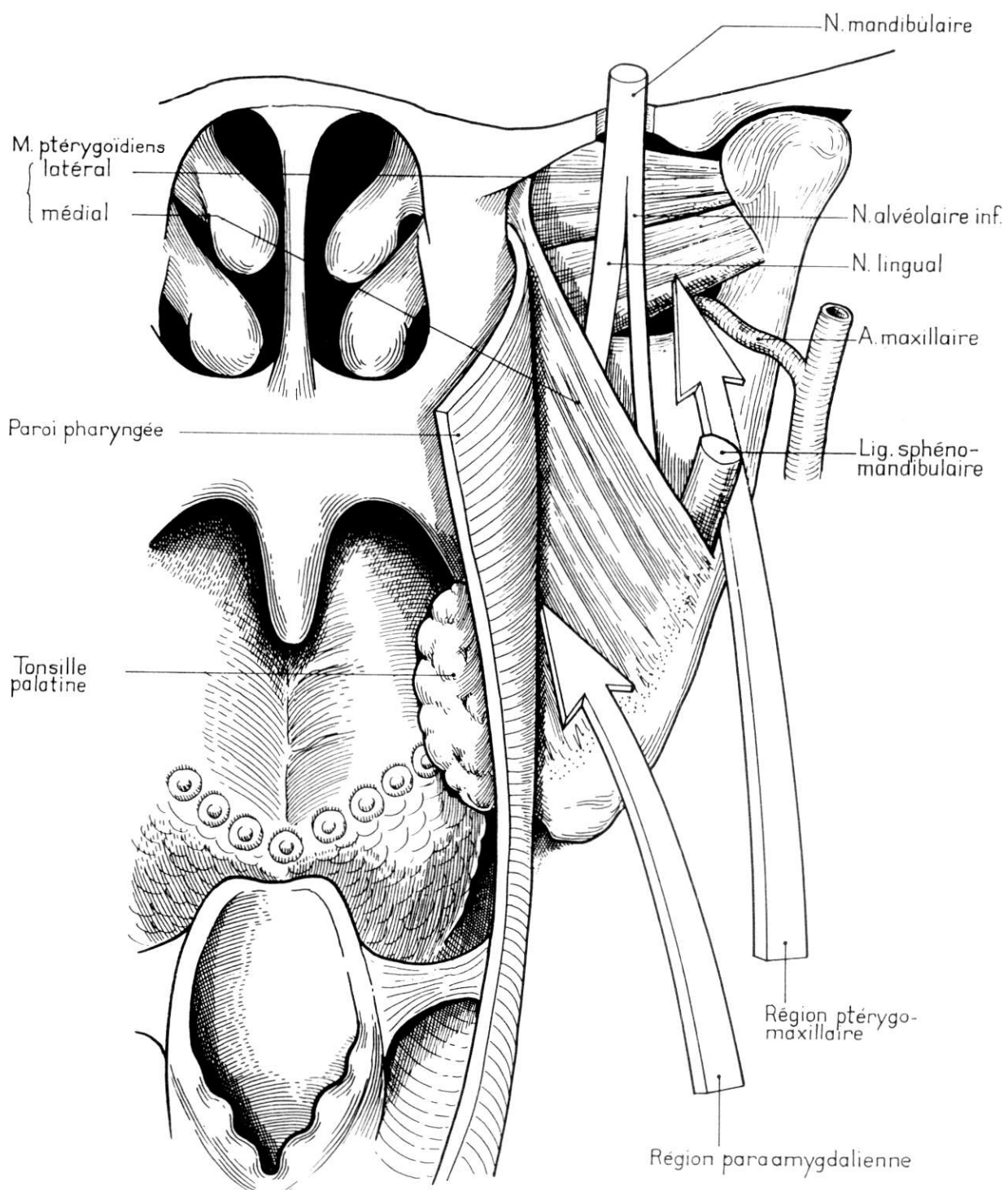

SITUATION DE LA RÉGION PARA-AMYGDALIENNE. — Vue postérieure.



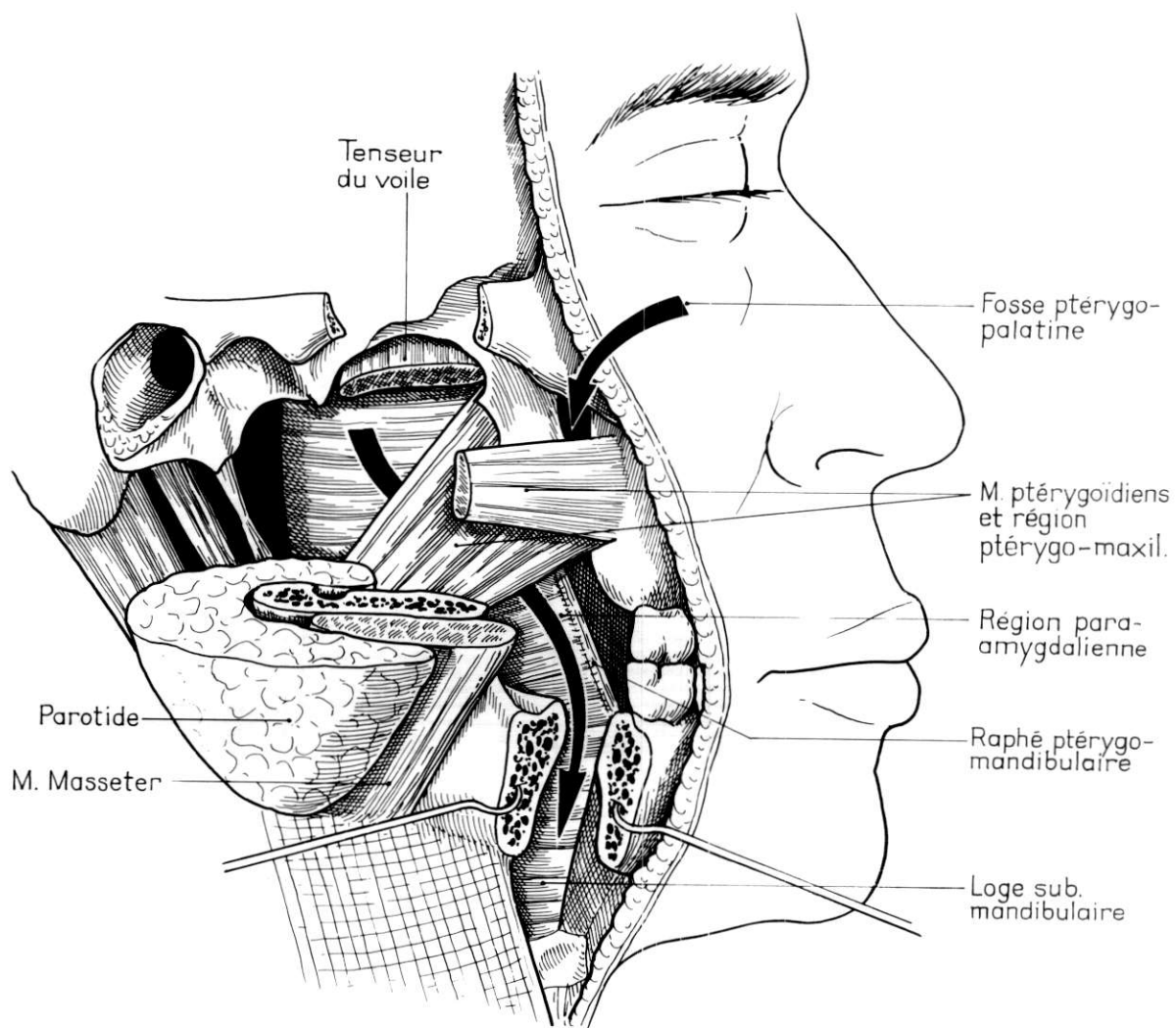

RÉGION PARA-AMYGDALIENNE
Vue latérale.



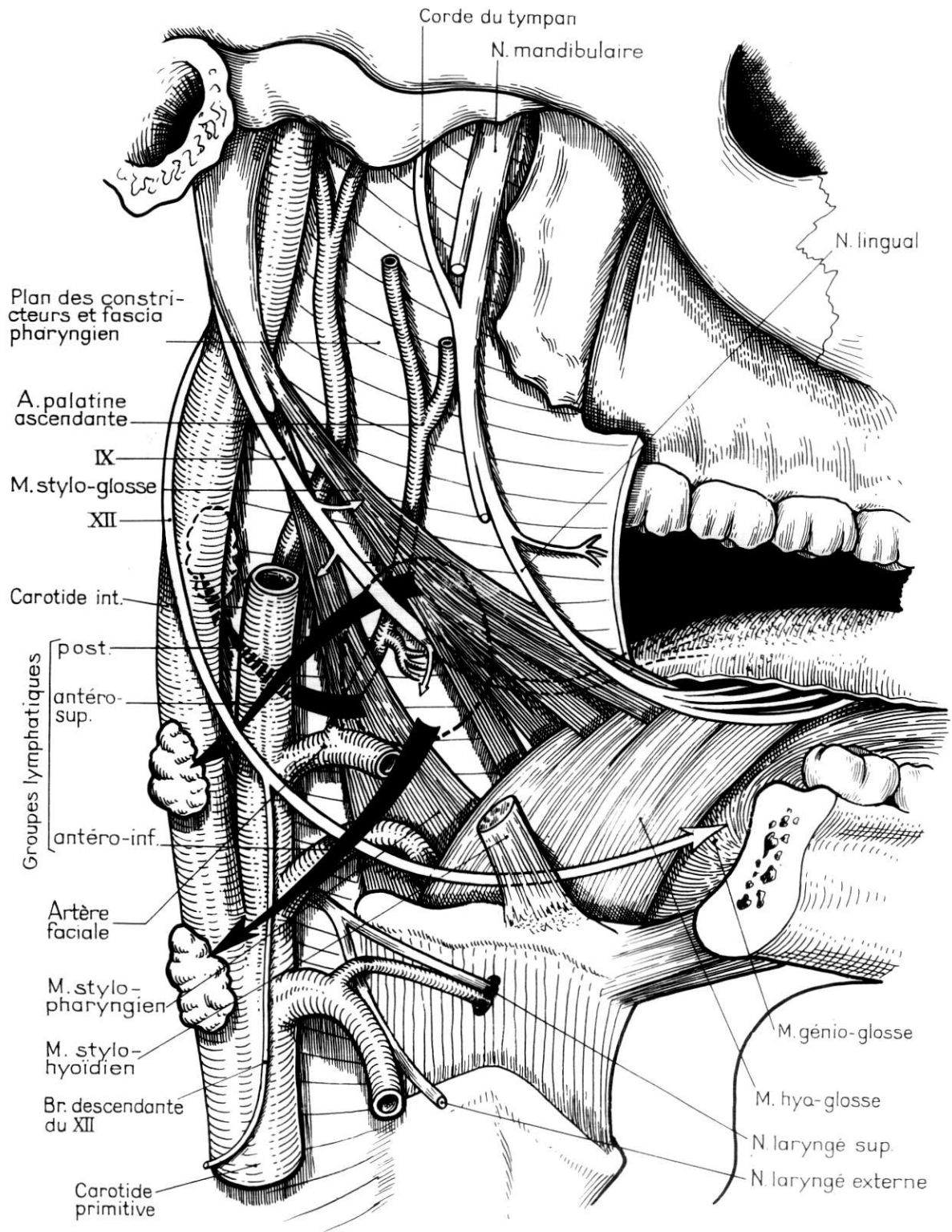

RAPPORTS VASCULO-NERVEUX.

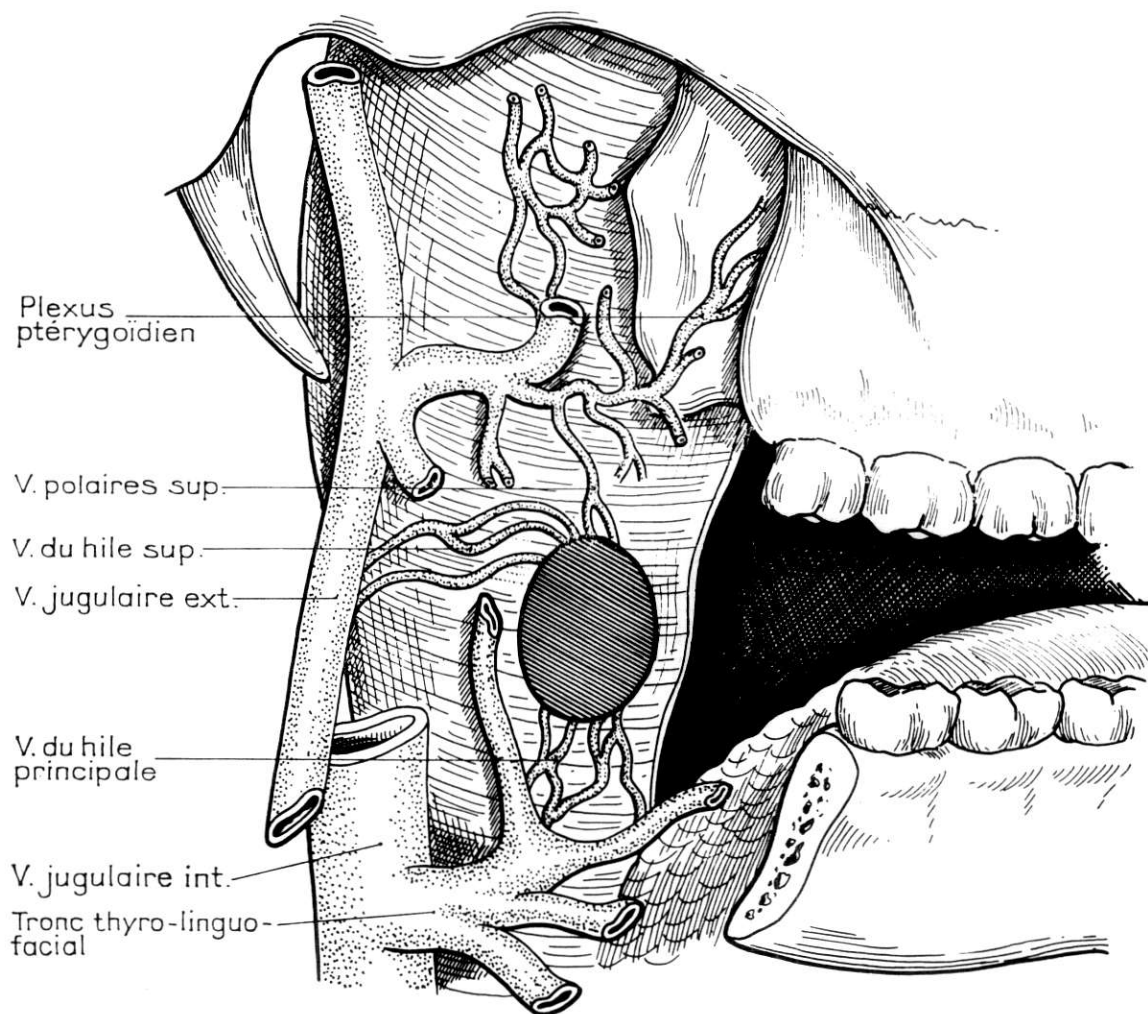

**VEINES.**